

PennHIP Report

Referring Veterinarian: Dr Chad Hunt	Clinic Name: Intermountain Pet Hospital Overland Rd
Email: petvet@intermountainpet.com	Clinic Address: 800 W Overland Rd Meridian, ID 83642
	Phone:
	Fax: (208) 888-4514

Patient Information

Client: Dinneen, Jenine	Tattoo Num:
Patient Name: Joy	Patient ID: 193107
Reg. Name: Spirit Bears AJoyful Noise	Registration Num: SS31273702
PennHIP Num: 191191	Microchip Num: 985112012035173
Species: Canine	Breed: GOLDEN RETRIEVER
Date of Birth: 10 Jan 2022	Age: 18 months
Sex: Female	Weight: 65 lbs/29.5 kgs
Date of Study: 10 Jul 2023	Date Submitted: 10 Jul 2023
Date of Report: 11 Jul 2023	

Findings

Distraction Index (DI): Right DI = 0.46, Left DI = 0.43.
Osteoarthritis (OA): No radiographic evidence of OA for either hip.
Cavitation/Other Findings: No cavitation present.

Interpretation

Distraction Index (DI): The laxity ranking is based on the hip with the greater laxity (larger DI). In this case the DI used is 0.46.

OA Risk Category: The DI is between 0.31 and 0.49. This patient is at mild risk for hip OA.

Distraction Index Chart:

GOLDEN RETRIEVER



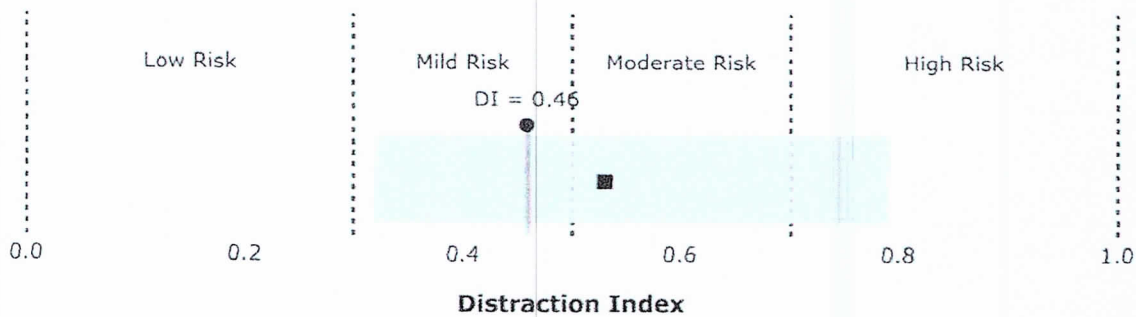

BREED STATISTICS: This interpretation is based on a cross-section of 25821 canine patients of the GOLDEN RETRIEVER breed in the AIS PennHIP database. The gray strip represents the central 90% range of DIs (0.32 - 0.79) for the breed. The breed average DI is 0.53 (solid square). The patient DI is the solid circle (0.46).

Orthopedic Foundation for Animals
Preliminary Elbow Dysplasia Evaluation Report



A Not-for-Profit
Organization

SPIRIT BEARS A JOYFUL NOISE, CGC
registered name

SS31273702
registration no.

GOLDEN RETRIEVER
breed

F
sex

film/test/lab #

01/09/2022
date of birth

985112012035173
tattoo/microchip/DNA profile

18
age at evaluation in months

2472549
application number

07/14/2023
date of report

Owner

JENINE DINNEEN
MIKE DINNEEN
110 PINE HEIGHTS DR
BOISE ID 83716

Veterinarian

INTERMOUNTAIN PET HOSPITAL
800 W OVERLAND RD
MERIDIAN ID 83642

Preliminary Elbow Dysplasia Evaluation Report

ELBOW JOINTS -- FLEXED LATERAL VIEW

negative for elbow dysplasia

L R

ELBOW DYSPLASIA

GRADE I

L _____ R _____

GRADE II

L _____ R _____

GRADE III

L _____ R _____

RADIOGRAPHIC FINDINGS

degenerative joint disease (DJD)

L _____ R _____

united anconeal process (UAP)

L _____ R _____

fragmented coronoid process (FCP)

L _____ R _____

osteochondrosis

L _____ R _____

G.G. KELLER, DVM, MS, DACVR
CHIEF OF VETERINARY SERVICES

Orthopedic Foundation for Animals
Preliminary Hip Dysplasia Evaluation Report



A Not-for-Profit
Organization

SPRIT BEARS A JOYFUL NOISE, CGC
registered name

SS31273702
registration no.

GOLDEN RETRIEVER
breed

F
sex

film/test/lab #

01/09/2022
date of birth

985112012035173
tattoo/microchip/DNA profile

18
age at evaluation in months

2472549
application number

07/14/2023
date of report

Owner

JENINE DINNEEN
MIKE DINNEEN
110 PINE HEIGHTS DR
BOISE ID 83716

Veterinarian

INTERMOUNTAIN PET HOSPITAL
800 W OVERLAND RD
MERIDIAN ID 83642

Preliminary Hip Dysplasia Evaluation Report

EXCELLENT HIP JOINT CONFORMATION
superior hip joint conformation as compared with
other individuals of the same breed and age

GOOD HIP JOINT CONFORMATION
well formed hip joint conformation as compared
with other individuals of the same breed and age

FAIR HIP JOINT CONFORMATION
minor irregularities of the hip joint conformation as
compared with other individuals of the same
breed and age

BORDERLINE HIP JOINT CONFORMATION
marginal hip joint conformation of indeterminate
status with respect to hip dysplasia at this time --
Repeat study in six months

MILD HIP DYSPLASIA
radiographic evidence of minor dysplastic
changes of the hip joints

MODERATE HIP DYSPLASIA
well defined radiographic evidence of dysplastic
changes of the hip joints

SEVERE HIP DYSPLASIA
radiographic evidence of marked dysplastic
changes of the hip joints

RADIOGRAPHIC FINDINGS

subluxation
 remodeling of femoral head/neck
 osteoarthritis/degenerative joint disease
 shallow acetabula
 acetabular rim/edge change

unilateral left right
 transitional vertebra
 spondylosis
 panosteitis

G.G. KELLER, DVM, MS, DACVR
CHIEF OF VETERINARY SERVICES